# CASE REPORT

# Hilar cholangiocarcinoma accompanied by pancreaticobiliary maljunction without bile duct dilatation 20 years after cholecystectomy : report of a case

Shinichiro Yamada, Mitsuo Shimada, Tohru Utsunomiya, Yuji Morine, Satoru Imura, Tetsuya Ikemoto, Hiroki Mori, Mami Kanamoto, Jun Hanaoka, Shuichi Iwahashi, Yu Saito, and Hiroki Ishibashi

*The Department of Surgery, the University of Tokushima, 3-18-15 Kuramoto-cho, Tokushima City, Tokushima, 770-8503, Japan* 

Abstract : Pancreaticobiliary maljunction (PBM) is associated with the occurrence of biliary cancer due to pancreatobiliary reflux. From the perspective of carcinogenesis, the treatment for PBM is controversial. We herein report a case of hilar cholangiocarcinoma 20 years after the occurrence of gallbladder cancer. A 75-year-old man was referred to our hospital regarding an obstructive jaundice and bile duct tumor. A cholecystectomy was performed for cholelithiasis on this patient 20 years ago, and cancer in situ was detected. Computed tomography (CT) and endoscopic retrograde cholangiopancreatography (ERCP) revealed a tumor of the portal hepatic region and PBM without dilatation of the bile duct. Adenocarcinoma was detected from bile cytology, and we diagnosed hilar cholangiocarcinoma. Despite the biliary decompression, jaundice was prolonged and the patient passed away. Our case suggests that not only cholecystectomy but also biliary diversion is needed for PBM regardless of the existence of bile duct dilatation. J. Med. Invest. 60 : 169-173, February, 2013

Keywords : pancreaticobiliary maljunction, hilar cholangiocarcinoma, cholecystectomy

## INTRODUCTION

Pancreaticobiliary maljunction (PBM) is a congenital anomaly defined as a union of the pancreatic and biliary ducts outside of the duodenal wall (1-3). The most important clinical feature is the frequent association of PBM with biliary cancers. As the abnormal sphincter muscle cannot functionally affect the union, two-way regurgitation (pancreatobiliary and biliopancreatic reflux) occurs, resulting in various pathological conditions in the biliary tract and pancreas (1-3). As the hydropressure in the pancreatic duct is usually higher than in the bile duct (4), pancreatic juice frequently refluxes into the bile duct through the anomalous junction, resulting in a high incidence of carcinogenesis in the biliary tract. From the perspective of carcinogenesis, the treatment of PBM especially without bile duct dilatation is controversial; either only a cholecystectomy should be performed, in which case an extrahepatic biliary duct resection would be unnecessary, or both an extrahepatic biliary duct resection and hepaticojejunostomy should be undertaken. We herein report a case of hilar cholangiocarcinoma that occurred 20 years after cholecystectomy for incidental gallbladder cancer, with PBM.

Received for publication November 6, 2012 ; accepted February 1, 2013.

Address correspondence and reprint requests to Mitsuo Shimada, M.D. FACS, Department of Digestive and Transplant Surgery, Institute of Health Bioscience, Graduate School of Medicine, the University of Tokushima, 3-18-15 Kuramoto, Tokushima, 770-8503, Japan and Fax: +81-88-631-9698.

#### CASE REPORT

A 75-year-old male was referred to our institute for jaundice and a tumor of the common bile duct. He was performed a cholecystectomy for cholelithiasis 20 years ago at a nearby hospital, and the histological finding revealed that the gallbladder had well-differentiated adenocarcinoma in situ. As further examinations of the biliary tract were not undertaken, the existence of pancreatobiliary maljunction (PBM) was not found at that time. In December 2010, the patient went to the hospital for general malaise and was diagnosed with jaundice. MRCP revealed a tumor in the hepatic portal region and dilatation of the intrahepatic bile duct. He was admitted to our institute, and examinations of the tumor were performed. Abdominal computed tomography (CT) showed a space occupied with lesions from the hilar to middle bile duct, with enhancement and intrahepatic bile duct dilatation (Figure 1a). Endoscopic retrograde cholangiopancreatography (ERCP) revealed stenosis of the hilar~ middle bile duct because of the tumor (Figure 1b). ERCP also showed that the main pancreatic duct joined the bile duct above the papilla of Vater (classification of PBM type B, Figure 1b). The diameter of the common bile duct was 10 mm. In light of the dilatation caused by the bile duct obstruction resulting from the tumor, we diagnosed PBM without dilatation of the bile duct. We performed endoscopic retrograde biliary drainage and adenocarcinoma was detected from bile cytology. We diagnosed hilar cholangiocarcinoma with PBM. As the abdominal CT showed swelling of the paraaortic lymph nodes, we decided that the operation could not be performed. For biliary decompression, an endoscopic retrograde biliary drainage (ERBD) tube was placed in the right hepatic duct. However, biliary decompression was not achieved with complete success due to the tumor in the hepatic portal region. The patient's general condition gradually worsened, and he passed away three months after admission. The diagnosis from the autopsy was hilar cholangiocarcinoma and pancreatobiliary maljunction (Figure 2 a, b). In the specimen obtained from the autopsy, HE staining showed that the tumor in the hepatic

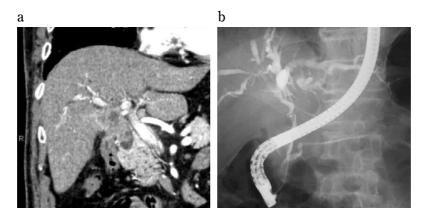

Figure 1. Findings of liver and bile duct. (a) findings of contrast enhanced CT. There is a tumor from the hepatic portal region to the middle bile duct with enhancement and intrahepatic bile duct dilatation. (b) findings of ERCP. Tumor causes stenosis of the hepatic portal region  $\sim$  middle bile duct, and the main pancreatic duct joined the bile duct above the papilla of Vater (classification of PBM type B).

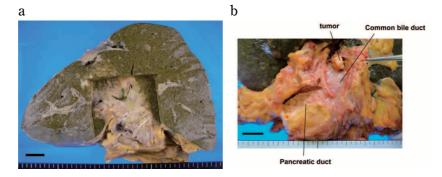

Figure 2. Specimen of autopsy. (a) total image of the liver. (b) findings of tumor invasion to middle bile duct and pancreaticobiliary maljunction. Scale bars, 2 cm. Diagnosis was hilar cholangiocarcinoma and pancreatobiliary maljunction.

portal region extended to the middle of the common bile duct (Figure 3a, b). K-ras and HDAC antibody staining were positive both in the cancerous part and non-cancerous part (Figure 4a-d).

## DISCUSSION

The pathological condition of PBM is such that the mixing of phospholipase A2 in pancreatic juice

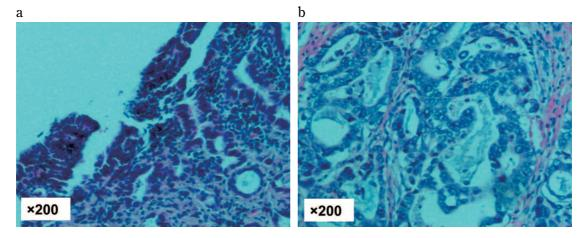

Figure 3. HE staining of cancerous part. (a) common bile duct,  $\times 200$  (b) hepatic portal region,  $\times 200$ 

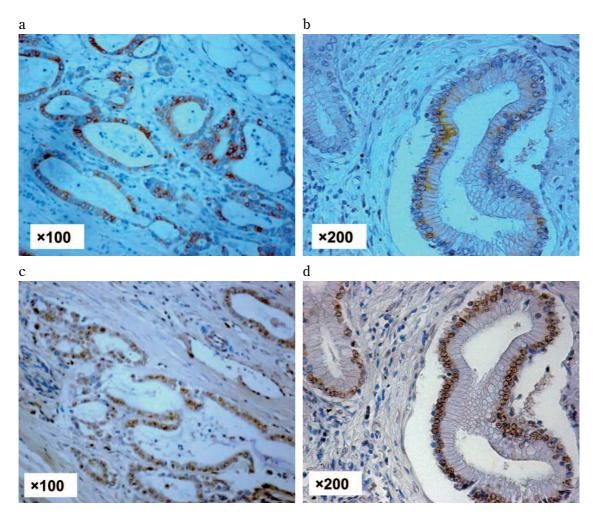

Figure 4. Immunohistochemical findings for k-ras and HDAC (a,b:k-ras, c,d:HDAC). (a) cancerous part,  $\times 100$  (b) non cancerous part,  $\times 200$  (intrahepatic bile duct) (c) cancerous part,  $\times 100$  (d) non cancerous part,  $\times 200$  (intrahepatic bile duct)

and bile will produces lysolecithin, which has severe cell toxicity. Repeated damage to, and restoration of, the biliary epithelium produces a variant accompanied by cellular atypical change (5), displaying a hyperplasia-dysplasia-carcinoma sequence (6, 7). From the perspective of carcinogenesis, the treatment of PBM, especially without bile duct dilatation, is controversial; either only a cholecystectomy should be performed, in which case an extrahepatic biliary duct resection would be unnecessary, or both an extrahepatic biliary duct resection and hepaticojejunostomy should be performed. It was reported that the cancer development rates of PBM in adults with dilatation of bile duct are 13.4% in the gallbladder, 7.0% in the bile duct, and 1.0% in the gallbladder+bile duct (8). Those of PBM without dilatation of the bile duct are 37.4% in the gallbladder, 3.1% in the bile duct, and 1.8% in the gallbladder+bile duct (8). This report has revealed that PBM has a background of biliary tract carcinogenesis regardless of whether it is with or without bile duct dilatation, and that we should pay attention to the carcinogenesis of the gallbladder in particular. Although the carcinogenesis rate of an undilated bile duct with PBM was the lowest among these data (3.1%), this rate is 200 times higher than that seen in usual carcinogenesis of the bile duct in Japan (9). These facts suggest that biliary diversion is necessary in the light of carcinogenesis. In terms of complication of biliary diversion, acute pancreatitis, pancreatic fistula, gastrointestinal bleeding and ileus can occur as early complication. However, these complications occur with low frequency and most of them recover by conservative management. Cholangitis and hepatolithiasis are reported to occur as late complication, and induced mainly by bile duct stenosis (10). As these complications can occur repeatedly, careful, long-term follow-up is important. About the molecular mechanism of carcinogenesis, K-ras are mainly discussed as a gene abnormality of mucosal epithelium. The genetic mutation of K-ras in the cancerous parts of early gallbladder cancer with PBM is seen at a level of 50%, higher than that of usual early gallbladder cancer (6%) (11). In terms of bile duct cancer, it was reported that K-ras mutation with PBM was detected at 60-100% in cancerous parts and at 40% in the noncancerous parts with or without dilatation of the bile duct (12, 13). In our case, since K-ras antibody staining was positive both in the cancerous and non-cancerous parts, there could have been a high potential for carcinogenesis in the bile duct.

From an epigenetic perspective, the status of histone acetylation, which is controlled by histone acetyltransferase (HAT) and histone deacetylase (HDAC), plays an important role in various gene expressions through the chromatin remodeling. Specifically, the aberrant activation of HDAC in tumor cells leads to diverse transcriptional gene repression, mainly involving the regulation of differentiation, angiogenesis, proliferation, migration, and metastasis (14, 15). Furthermore, it was reported that HDAC inhibitor decrease the expression of k-ras (16), and HDAC may influence on k-ras activity in mechanism of carcinogenesis. In our case, HDAC staining was positive both in the cancerous and non cancerous parts. Repeated damage to, and restoration of, the biliary epithelium, can lead to aberrant activation of HDAC, and relate to the overexpression of k-ras and potential for carcinogenesis.

In conclusion, we experienced a case of hilar cholangiocarcinoma with PBM 20 years after the occurrence of gallbladder cancer, and we suggest that surgery to separate the pancreatic juice and bile along with a cholecystectomy is needed for PBM, regardless of the existence or otherwise of bile duct dilatation.

# CONFLICT OF INTEREST STATEMENT

Shinichiro Yamada and other co-authors have no conflict of interest.

#### REFERENCES

- 1. Babbitt DP : Congenital choledochal cyst : new etiological concept based on anomalous relationships of common bile duct and pancreatic bulb. Ann Radiol 12 : 231-41, 1969
- 2. Matsumoto Y, Fujii H, Itakura J, Matsuda M, Nobukawa B, Suda K : Recent advances in pancreaticobiliary maljunction. J Hepatobilialy Pancreat Surg 9 : 45-54, 2002
- 3. Wistuba II, Albores-Saavedra J : Genetic abnormalities involved in the pathogenesis of gallbladder carcinoma. J Hepatobilialy Pancreat Surg 6 : 237-44, 1999
- 4. Kamel D, Paakko P, Nuorva K, Vahakangas K, Soini Y : p53 and epithelial dysplasias of the gallbladder. J Clin Pathol 170 : 67-72, 1993
- 5. Kamisawa T: Clinical implications and pathophysiology of pancreatobiliary and biliopancreatic

reflux. Journal of Japan Biliary Association 21: 497-505, 2007

- 6. Shimada K, Yanagisawa J, Nakayama F : Increased lysophosphatidylcholine and pancreatic enzyme content in bile of patients with anomalous pancreaticobiliary ductal junction. Hepatology 13 : 438-444, 1991
- Tsuchida A, Itoi T : Carcinogenesis and chemoprevention of biliary tract cancer in pancreaticobiliary maljunction. World J Gastrointest Oncol 2 : 130-135, 2010
- 8. Morine Y, Mori H, Utsunomiya T, Imura S, Ikemoto T, Ishibashi H : Epidemiology and Clinical features of Pancreaticobiliary Maljunction. Journal of Japan Biliary Association 25 : 133-140, 2011
- 9. Matsuda T, Marugame T, Kamo K, Katanoda K, Ajiki W, Sobue T : The Japan Cancer Surveillance Research Group. : Cancer incidence and incidence rates in Japan in 2003 :based on data from 13 population-based cancer registries in the Monitoring of Cancer Incidence in Japan (MCIJ) project. Japanese Journal of Clinical Oncology 39 : 850-858, 2009
- 10. Todani T, Watanabe Y, Urushihara N, Noda T, Morotomi Y: Biliary complications after

excisional procedure for choledochal cyst. J Pediatr Surg 30 : 478-481, 1995

- Hanada K, Itoh M, Fujii K, Tsuchida A, Ooishi H, Kajiyama G : K-ras and p53 mutations in stage I gallbladder carcinoma with an anomalous junction of the pancreaticobiliary duct. Cancer 77 : 452-458, 1996
- 12. Motojima K, Tsunoda T, Kanematsu T, Nagata Y, Urano T, Shiku H : Distinguishing pancreatic carcinoma from other periampullary carcinomas by analysis of mutations in the Kirstenras oncogene. Ann Surg 214 : 657-662, 1991
- Watanabe M, Asaka M, Tanaka J, Kurosawa M, Kasai M, Miyazaki T : Point mutation of Kras gene codon 12 in biliary tract tumors. Gastroenterology 107 : 1147-1153, 1994
- 14. Glozak MA, Seto E: Histone deacetylases and cancer. Oncogene 26: 5420-5432, 2007
- 15. Weichert W : HDAC expression and clinical prognosis in human malignancies. Cancer Lett 280 : 168-176, 2009
- 16. Biran A, Brownstein M, Haklai R, Kloog Y: Downregulation of survivin and aurora A by histone deacetylase and RAS inhibitors : a new drug combination for cancer therapy. Int J Cancer 128 : 691-701, 2011